Published online 2014 May 15.

Research Article

Prevalence of Ocular Findings in Patients with Vitiligo

Golnaz Mehran¹; Maasomeh Rohani nasab^{2,3,*}; Amir Reza Hanifnia⁴; Ali Reza Foroutan⁵; Zahra Mehrnahad⁴; Ali Ahadian⁵; Sahar Mohammadpour⁵

¹Skin and Stem Cell Research Center, Rassoul Akram Hospital, Tehran University of Medical Sciences, Tehran, Iran

²Rassoul Akram Hospital, Tehran University of Medical Sciences, Tehran, Iran

³Skin Diseases and Leishmaniasis Research Center, Isfahan University of Medical Sciences, Isfahan, Iran ⁴Department of Dermatology, Rassoul Akram Hospital, Tehran University of Medical Sciences, Tehran, Iran

⁵Eye Research Center, Rassoul Akram Hospital, Tehran University, Tehran, Iran

*Corresponding author: Maasomeh Rohaninasab, Skin Diseases and Leishmaniasis Research Center, Isfahan University of Medical Sciences, Isfahan, Iran. Tel: +98-9126977043, Fax: +98-2122144291, E-mail: masoomehrohani@yahoo.com

Received: November 12, 2013; Revised: November 30, 2013; Accepted: April 5, 2014

Background: Vitiligo involves 1% of the population and is equally seen in all races and in both genders. It is a multifactorial polygenic disorder, although various hypotheses have been proposed including autoimmunity, viral infection, biochemical, neural and oxidant/ antioxidant theories (oxygen radical species), yet the exact mechanism of the disease has not been yet established.

Objectives: To evaluate the prevalence of ocular findings in patients with vitiligo and reveal risk factors or possible associations that might increase the risk of ocular manifestations.

Patients and Methods: In this cross-sectional study, 92 patients previously diagnosed as cutaneous vitiligo referred to the dermatology clinic of Rassoul Akram Hospital from April 2007 to September 2008, were examined for ocular abnormalities. The data of the patients including age, gender, duration of vitiligo, positive family history, association with autoimmune diseases, and anatomic distribution of depigmented macules were recorded. Next, an ophthalmologist at the hospital's ophthalmology clinic examined the patients to detect depigmentation of eyelids, poliosis and signs of uveitis as well as signs of retinal atrophy or hypopigmentation by a direct ophthalmoscope. Corneal sensation and intraocular pressure (IOP) were evaluated to rule out infection and glaucoma in patients with uveitis. All recorded data were analyzed by the Social Sciences Statistical Software (SPSS version 15) using Chi-square tests and t-test.

Results: This cross-sectional study included 92 patients (47 males and 45 females) with mean age of 32.1 ± 13.16 years (ranging from nine to 61 years of age). Mean duration of vitiligo was 10.84 ± 10.17 years. The most common distribution of the lesions was on the upper limbs (60.8%) and the least was on the genital region (10.8%). Positive family history was found in 26(28.3%) patients. Diabetes and Hypothyroidism were found in 10(10.86%) and 9(9.87%) patients, respectively. Ocular problems were discovered in 19(20.7%) patients with mean age of 41.26 ± 10.7 years, including uveitis in 10(10.9%), optic atrophy in 4(4.3%) and retinal hypopigmentation in 5(5.4%) patients. Mean age of cases with positive ocular findings was significantly higher than those without ocular findings (29.6 ± 12.7 years, P < 0.0001). Mean duration of vitiligo was significantly longer in patients with positive ocular findings (P > 0.05). Ocular findings were statistically more in patients with positive family history of vitiligo (P = 0.001) and with associated autoimmune diseases (P = 0.01). No significant association was found between anatomical distribution of depigmented macules and ocular findings (P > 0.05).

Conclusions: Ocular findings are important and assessable in patients with vitiligo. Older age and duration of vitiligo can increase the risk of ocular abnormalities and patients with positive family history and autoimmune disorders should be prioritized for screening.

Keywords: Vitiligo; Ocular Findings; Cutaneous; Depigmented Macules; Uveitis

1. Background

Vitiligo is an acquired, chronic, idiopathic disease characterized by circumscribed depigmented macules (1) and patches that might enlarge slowly. Clinically, vitiligo is classified into localized, generalized and universalis. Vitiligo involves 1% of the population and is seen equally in all races and in both genders (2). It is a multifactorial polygenic disorder, although various hypotheses have been proposed including autoimmunity, viral infection, biochemical, neural and oxidant/antioxidant theories (oxygen radical species), yet the exact mechanism of the disease has not been established yet (3).

Eyes are one of the most important organs that might be involved in patients with vitiligo (4). Recent studies have indicated a strong association between vitiligo and

Implication for health policy/practice/research/medical education:

To evaluate the prevalence of ocular findings in patients with vitiligo and determine risk factors or possible associations that might increase the risk of ocular manifestations.

Copyright @2014, Skin and Stem Cell Research Center, published by Kowsar Corp. This is an open-access article distributed under the terms of the Creative Commons Attribution License, which permits unrestricted use, distribution, and reproduction in any medium, provided the original work is properly cited.

ocular findings (4). Vitiligo can involve the appearance of eyes inducing depigmentation of eyelids and poliosis (4, 5). It is well known that the uveal tract and retinal pigment epithelium contain pigment cells and association of vitiligo with inflammation of the uveal tract has long been recognized, primarily in the form of uveitis, as seen in Vogt-Koyanagi-Harada and Alezzandrini syndromes (6, 7).

2. Objectives

To evaluate the prevalence of ocular findings in patients with vitiligo and reveal any risk factors or possible associations that might increase the risk of ocular manifestations.

3. Patients and Methods

In this study, 92 patients with previously documented cutaneous vitiligo of any type were examined for ocular abnormalities from April 2007 to September 2008, at the Rassoul Akram Hospital. The demographic features of the patients including age, gender, duration of vitiligo, presence of associated autoimmune disease and its type, positive family history, as well as the anatomical distributions of depigmented macules were recorded. Vitiligo patches were distributed on the head, neck, trunk, upper and lower extremities and genitalia. Standard ocular examinations including visual acuity test, external examination, biomicroscopy and dilated fundoscopy were performed. The results were recorded in related flow sheets and were analyzed using the SPSS software version 15 by t-test and chi-square test.

4. Results

In this study, 92 patients including 47 (51.1%) male and 45 (48.9%) female, with documented Vitiligo were enrolled. The mean age of the participants was 32.1 ± 13.16 years (ranging from 9 to 65 years of age). The mean duration of disease was 10.84 \pm 10.17 years. Ocular abnormalities were found in 19 (20.7%) patients including retinal hypo pigmentation in 5 (5.4%), optic atrophy in 4 (4.3%) and uveitis including any type of uveitis in 10 (19.0%) patients. In 26 (28.3%) patients, first-degree relatives had vitiligo (Table 1). Positive history of autoimmune diseases was found in 19 (17.48%) patients (Table 2) including diabetes mellitus and hypothyroidism in ten and nine patients, respectively. Depigmented macules were seen mostly on the upper extremities (60.8%); genitalia had the lowest percentage of distribution (10.8%). The mean age of patients who had ocular findings was significantly higher than those without these problems (P < 0.0001). In addition, the duration of Vitiligo was longer in patients with ocular findings (P > 0.0001) (Figure 1).

Family History	Ophthalmic Involvement		Total
	Yes	No	
Yes	15 (57.7)	11 (42.3)	26 (100)
No	58 (79.3)	8 (20.7)	66 (100)

Table 2. Ocular Findings in Patients With Vitiligo According to Associated Disease a					
Associated Diseases	Ophthalmic Involvement		Total		
	Yes	No			
Yes	62 (84.9)	11 (15.1)	73 (100)		
No	11 (57.9)	8 (42.1)	19 (100)		
Total	73 (79.3)	19 (20.7)	92 (100)		

^a Data are presented in NO. (%).

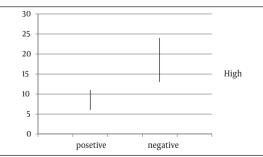

Figure 1. Ocular Finding in Patients With Vitiligo According to Disease Duration

No statistically significant association was found between sex and ocular findings (P > 0.05, Table 3). Ocular findings in patients with positive family history were significantly more prevalent than in those without ocular problems (P = 0.001) (Table 2). No statistically significant association was found between anatomical distribution of depigmented macules and ocular abnormalities (P >0.05). Positive history of autoimmune disorders was significantly more common in patients with positive ocular findings than in those without ocular problems (P = 0.01).

Fable 3. Ocular Findings in Patients With Vitiligo According to Gender ^a					
Gender	Ophthalmic Involvement		Total		
	Yes	No	-		
Male	37 (78.7)	10 (21.3)	47(100)		
Female	36 (80)	9 (20.0)	45 (100)		

^a Data are presented in NO. (%).

5. Discussion

Destruction of melanocytes in vitiligo is caused by combination of immunological and cytotoxic mechanisms. In addition to cutaneous melanocyte, melanin-containing cells of leptomeninges, inner ear and eyes might be destroyed. With regards to eye changes, it should be recalled that two distinct populations of pigment-bearing cells exist: the uveal melanocytes and pigment epithelium (8). Destruction of uveal melanocytes and pigment epithelium in patients with vitiligo was first documented by Albert et al. (9), who reported various abnormalities in 112 patients, including uveitis, retinal pigment epithelial hypopigmentation, choroidal scars, pigment clumping and transillumination defects. In the same year, Rosenbaum et al. (10) reported a case of bilateral retinal pigment epithelial changes associated with periorbital vitiligo and seizure. Four years later, Albert et al. (9) found asymptomatic and symptomatic retinal pigment epithelium atrophy in 27% of 223 patients with vitiligo; this was the only controlled study so far that compared ocular findings in patients with vitiligo and psoriasis and demonstrated a significant increase in retinal pigment epithelium atrophy or hypopigmentation in patients with vitiligo. In a subsequent study by Cowan et al. (11) ocular inflammation was not found as a major feature in patients with vitiligo and 40% of patients showed some degree of fundal pigment findings including pigment clump, focal hypo pigmented spots, and choroidal nevi. The most common ocular findings in our study were peripapillary atrophy around the optic nerve, atrophy of retinal pigment epithelium and diffuse and focal hypopigmented spots on the retina. During 2006, a study done on 45 patients with vitiligo examined for ocular findings (5) in addition to evaluation of demographic features including age, gender, duration of vitiligo, association with autoimmune disease and anatomical distribution of depigmented macules to evaluate any probable association with ocular abnormalities. The results showed ocular abnormalities including iritis, peripapillary atrophy, pigmented epithelium atrophy and focal hypopigmented spots in ten (22.23%) patients (5). Anatomical localization, primarily periorbital, and to a lesser extent vitiligo of the genitalia were reported to be the most probable alerting features for ocular findings. Another study performed on 150 patients with vitiligo during 2007, revealed 24 (16%) cases of ocular problems including uveitis and pigment

abnormalities in iris and retinas in which 18 patients had hypothyroidism, diabetes mellitus or alopecia as an autoimmune disease. The ocular findings of our study were similar to those of the literature and were not associated with any other abnormalities.

It is evident that multiple ocular abnormalities might be found in patients with vitiligo. Many ocular abnormalities are non-specific in character and distribution; however, they might be ascribed mostly to immunological processes in vitiligo. In this study, we aimed to determine any features that might be related to ocular findings. Our study revealed a significant association between age and duration of vitiligo with ocular findings and showed that positive family history was an important risk factor for patients presenting ocular problems. The prevalence of ocular findings was significantly higher in patients with autoimmune diseases. Our findings were similar to recent studies and showed that with increasing age and duration of vitiligo, the risk of ocular findings was greater. In addition, having a positive family history and autoimmune disease were important risk factors that increased ocular findings. This study showed that ocular problems are important and assessable findings in patients with vitiligo. In addition, aging and duration of vitiligo can increase the risk of ocular abnormalities and patients with a positive family history and autoimmune disease should be on priority of screening.

Acknowledgements

There are no acknowledgments.

Authors' Contribution

All authors participated equally in this study.

Financial Disclosure

There was no conflict of interest.

Funding/Support

The study was self-funded.

References

- 1. Burns T, Breathnach S, Cox N, Griffiths C. Rook's Textbook of Dermatology, 4 Volume Set.USA: John Wiley & Sons; 2010.
- 2. Moschella P. Hurley: Dermatology.USA; 1975.
- 3. Freedberg IM, Fitzpatrick TB. *Fitzpatrick's dermatology in general medicine*.United States: McGraw-Hill, Health Professions Divi-

sion; 1999.

- Biswas G, Barbhuiya JN, Biswas MC, Islam MN, Dutta S. Clinical pattern of ocular manifestations in vitiligo. J Indian Med Assoc. 2003;101(8):478–80.
- Bulbul Baskan E, Baykara M, Ercan I, Tunali S, Yucel A. Vitiligo and ocular findings: a study on possible associations. J Eur Acad Dermatol Venereol. 2006;20(7):829–33.
- 6. Odom RB, James WD, Berger TG. Andrews' diseases of the skin: clinical dermatology. 9th edUSA: Saunders; 2000.
- 7. Habif TP. Clinical dermatology. 9th edUSA: Elsevier Health Sciences; 2009.
- Wagoner MD, Albert DM, Lerner AB, Kirkwood J, Forget BM, Nordlund JJ. New observations on vitiligo and ocular disease. *Am J Ophthalmol*. 1983;96(1):16–26.
- Albert DM, Nordlund JJ, Lerner AB. Ocular abnormalities occurring with vitiligo. Ophthalmology. 1979;86(6):1145–60.
- 10. Rosenbaum J, Bunke A, Cooperman E, Gombos GM. Bilateral retinal pigment epithelium changes associated with periorbital vitiligo and seizure disorders. *Ann Ophthalmol.* 1979;**11**(8):1191-3.
- 11. Cowan CJ, Halder RM, Grimes PE, Chakrabarti SG, Kenney JJ. Ocular disturbances in vitiligo. J Am Acad Dermatol. 1986;15(1):17-24.